David F Anderson, Pierre Ellies, Renato T F Pires, Scheffer C G Tseng

Abstract

Aim—To examine the efficacy, safety, and long term outcomes of amniotic membrane transplantation for corneal surface reconstruction in cases of partial limbal stem cell deficiency.

Methods—17 eyes of 15 patients with partial limbal stem cell deficiency underwent superficial keratectomy of the conjunctivalised corneal surface followed by amniotic membrane transplantation. Cases were followed up for at least a year.

Results-All eyes exhibited a stable, intact corneal epithelial surface after a mean follow up period of 25.8 months with no eyes developing recurrent erosion or persistent epithelial defect. The mean time to re-epithelialisation was 22.8 days. Overall improvement in visual acuity was observed in 92.9% of 14 eyes with visual potential. Of those, five eyes gained six or more lines, two eyes gained between four and five lines, six eyes gained between one and three lines, and one eye lost three lines of Snellen acuity. Pain and photophobia were abolished in 86% of cases and substantially reduced in 14%, with all eyes exhibiting decreased vascularisation and inflammation at final follow up.

Conclusions—Amniotic membrane transplantation appears to be a safe and effective method of restoring a stable corneal epithelium for cases of partial limbal stem cell deficiency and can be considered as an alternative to limbal autograft or allograft. (Br J Ophthalmol 2001;85:567–575)

Corneal epithelial stem cells are located at the limbus,12 which is the anatomical junction between the corneal and conjunctival epithelia. This specialised area harbours a unique stromal microenvironment that is crucial for the survival and function of corneal epithelial stem cells (reviewed by Tseng³). Diseases that destroy limbal epithelial stem cells or their stromal microenvironment can lead to limbal stem cell deficiency (LSCD) (for reviews see Tseng³ and Tseng and Sun⁴). Patients suffering from LSCD complain of photophobia and reduced vision as a result of recurrent or persistent corneal epithelial defects. Histopathologically, LSCD is characterised by progressive invasion of conjunctival epithelial cells onto the cornea, superficial

vascularisation, destruction of the corneal basement membrane, and chronic inflammatory cell infiltration.⁵ These pathological changes explain why corneas characterised by LSCD are not good candidates for conventional keratoplasty.

Whether LSCD involves only part of the limbus (termed partial LSCD) or the entire limbus (termed total LSCD) of one eye, an autologous source of limbal epithelial stem cells can be transplanted. This procedure has been shown to restore the corneal surface more effectively than conjunctival transplantation in a rabbit model,⁶ and has been practised successfully by many to relieve the ocular discomfort experienced by many patients and to restore their vision and corneal surface.7-21 One major concern, however, about the autologous transplantation of limbal epithelial stem cells is the wellbeing of the donor fellow eye, from which one third to a half of the limbal circumference has been removed. The possibility of future abnormal corneal epithelial wound healing has been raised following the observation that rabbit corneas with similar limbal removal develop LSCD when the central corneal epithelium is subsequently removed.^{22 23} Although this complication has not been observed in most of the clinical reports cited above (also reviewed by Holland and Schwartz²⁴), a recent report of three cases did show that the donor eve developed pseudopterygium.²⁵ This potential complication may also apply to the use of limbal epithelial stem cells obtained from an allogeneic source—that is, HLA matched living donors.¹² ¹³ ²⁶ One solution, which does not risk compromise of the donor eye, is the use of limbal epithelial stem cells obtained from non-matched cadavers.^{12 17 27-30} Both techniques of allogeneic transfer, however, carry with them the potential for systemic toxicity arising through the use of cyclosporin A^{12 17 27-29} or FK506³⁰ which is necessary, and probably needs to be used indefinitely, to prevent allograft rejection. Even with the use of systemic immunosuppression, the success rate for keratolimbal allografts declines from 75% to 85% in the first year to 50% in the third year.³¹

An alternative solution to these issues is to perform amniotic membrane transplantation (AMT). We have previously reported our preliminary experience³² demonstrating that AMT can help to restore corneas with partial LSCD without the transplantation of limbal epithelial stem cells. As no specific marker for limbal stem cells has been described, and the maximum lifespan of transient amplifying cells

Ocular Surface and Tear Center, Department of Ophthalmology, Bascom Palmer Eye Institute, Miami, Florida, USA D F Anderson P Ellies R T F Pires S C G Tseng

Department of Cell Biology and Anatomy, University of Miami School of Medicine, Miami, Florida, USA D F Anderson P Ellies S C G Tseng

Correspondence to: Scheffer C G Tseng, MD, PhD, Bascom Palmer Eye Institute, William L McKnight Vision Research Center, 1638 NW 10th Avenue, Miami, FL 33136, USA stseng@bpei.med.miami.edu

Accepted for publication 7 December 2000

Table 1 Clinical characteristics of patients with partial limbal stem cell deficiency

Patient/ age/sex	Eye	No of previous procedures	LSCD (degrees) /TAC	Diagnosis	Visual acuity						
					Preop	Postop	Change (lines)	Follow up (months)	Epithelial healing (days)	IC	Notes
1/30/M	RE	0	300	Chemical burn	20/30	20/30	0	22	20	_	
2/4/M	LE	1	350	Radiation keratopathy	HM	1/200	0	17.2	—		Radiation neuropathy Stromal revascularisation
3/45/M	RE	2	150	Chemical burn	20/100	20/400	-3	12	30	Yes	revasediarisation
4/35/M	RE	0	270	Chemical burn	20/60	20/25	4	33	_	_	Stromal revascularisation
5/39/M	LE	0	150	Chemical burn, BK/PED	HM	20/40	10	37	30	_	
6/26/M	RE	0	180	Chemical burn, Symblepharon	20/300	20/25	9	32	18	—	
7/40/F	LE	0	330	Chemical burn, Dry eye	20/300	20/40	7	34	60	Yes	Stromal revascularisation
8/44/F	LE RE	0	300 270	CL induced keratitis CL induced keratitis	20/400 20/400	20/25 20/25	12	23 20.6		Yes	
9/65/F	LE	4	120	HSK, fungal keratitis, multiple surgeries	LP	LP	0	14	_	Yes	Eviscerated for phthisis bulbi
10/37/F/	RE LE	0	240 240	Idiopathic Idiopathic	20/400 20/100	20/40 20/60	83	25 23	75	—	Stromal revascularisation
11/68/M	RE	5	90	Multiple glaucoma surgeries	20/200	20/50	5	25	13	—	
12/74/M	LE	0	330	CIN	5/200	20/400	1	18	_	_	ARMD
13/28/F	LE	0	300	Chemical burn	20/25	20/20	1	21	_	_	
14/52/F	RE	1	350 Yes	Idiopathic	20/100	20/30	6	13	30	Yes	Treated with CsA
15/47/M	LE	0	350 Yes	Chemical burn	20/25	20/20	1	14.8	15	Yes	

ARMD = age related macular degeneration; BK = band keratopathy; CIN = conjunctival intraepithelial neoplasia; CL = contact lens; CsA = cyclosporin A; 5-FU = 5-fluorouracil; HSK = herpes simplex keratitis; IC = impression cytology; LSCD = limbal stem cell deficiency; RE = right eye; LE = left eye; PED = persistent epithelial defect; TAC = central transient amplifying cells intact; VA = visual acuity; HM = hand motion; LP = light perception; — = not recorded.

(corneal epithelial basal progenitor cells committed to epithelial cell differentiation) is thought to be between 3 and 6 months, the best indication that successful stem cell function has been restored is the presence of a normal corneal epithelium for at least 1 year following a transplantation procedure. In the present study, we provide evidence that preserved amniotic membrane is a suitable matrix to maintain and expand limbal epithelial stem cells in vivo and is capable of restoring and maintaining the long term stability of an intact and stable corneal epithelial surface.

Methods

PATIENTS

All patients were enrolled under a protocol approved by the medical science subcommittee for the protection of human subjects in research of the University of Miami School of Medicine, Miami, FL, USA. Written informed consent was obtained from each participant following the explanation of the nature, risks, and possible adverse consequences of the procedure according to the tenets of the Declaration of Helsinki. To ensure standardisation, one surgeon (SCGT) performed all surgery at the Bascom Palmer Eye Institute (BPEI), Miami, USA, between July 1996 and January 1999. All of the 17 consecutive cases exhibited partial LSCD with between 90° and almost 360° of limbal involvement, and were followed up for a minimum period of 12 months after AMT. The diagnosis of LSCD was made either clinically by the loss of limbal palisade of Vogt³³ or in selected cases by the demonstration of goblet cell mucin at the corneal surface using impression cytology as previously reported.^{32 34} The aetiologies of LSCD included chemical burns (eight eyes), idiopathic causes (three eyes), multiple surgery (two eyes), contact lens

related keratopathy (two eyes), radiation induced LSCD (one eye), and conjunctival intraepithelial neoplasia (one eye) (Table 1). Among these 17 eyes, 12 did not have previous surgery while five eyes had between one to five previous surgeries or radiation therapy.

AMNIOTIC MEMBRANE TRANSPLANTATION

Preserved human amniotic membrane (AM) was obtained from Bio-Tissue (South Miami, FL, USA) following methods previously been described^{32 35 36} from donors^{32 36} seronegative for HIV, human T cell leukaemia virus, hepatitis B virus, hepatitis C virus, and syphilis at delivery and 6 month post partum. All patients, apart from one child who received a general anaesthetic (case No 2), were anaesthetised using a retrobulbar block. Several drops of 1:1000 adrenaline (epinephrine) were initially applied to the ocular surface to prevent excessive bleeding. The intact corneal epithelium and adjacent healthy limbal epithelium were then protected by Healon (Pharmacia, Kalamazoo, MI, USA). A conjunctival peritomy was performed at the limbus only in the area of LSCD (Fig 1A and B) and subconjunctival fibrotic tissue was removed (Fig 1C), usually resulting in a conjunctival recession of 5-7 mm from the limbus. In cases of subtotal LSCD the peritomy was extended to 360° of the limbus. This conjunctival recession enabled the identification of a surgical plane between the fibrovascular corneal pannus and the underlying episclera so that a superficial keratectomy could be performed by blunt dissection over the involved corneal surface (Fig 1D). Following thaw at room temperature, AM was removed from its storage medium, peeled from the nitrocellulose backing paper to which its stromal surface was adherent, and placed over the healthy limbus and adjacent cornea (that is, with an intact epithelium) with the

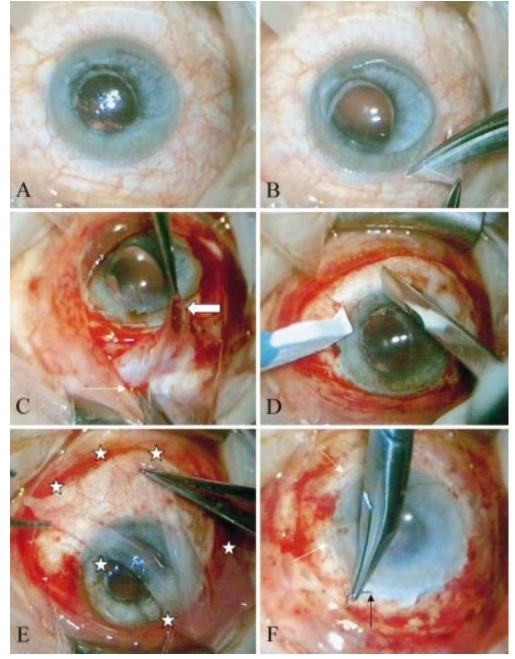

Figure 1 Intraoperative steps of amniotic membrane transplantation (AMT). A nearly total limbal stem cell deficiency (LSCD) was noted in case No 14 (A). Following application of Healon to protect the remaining central corneal epithelium, a conjunctival peritomy was performed at the limbus in the area of LSCD (B). While elevating the conjunctival edge (thin white arrow), subconjunctival fibrous tissue (thick white arrow) was excised (C). A superficial keratectomy was performed to excise the peripheral corneal pannus (D). AM (outlined by white stars) was placed to cover the corneal epithelium and the perilimbal scleral defect (E). A purse string 10/0 nylon suture (white arrows) was used to secure the membrane to the perilimbal region (black arrow) and tightly adherent onto the corneal surface (F).

basement membrane side facing up (Fig 1E). Adherence of the membrane to the touch of a Weckcel sponge (Edward Weck & Company, Inc, NC, USA) verified the stromal side and was used to orient AM. The membrane was sutured into place with interrupted 10/0 nylon bites to the cornea if LSCD involved less than 2 clock hours, or a purse string suture if more than 2 clock hours. A running purse string suture with 10/0 nylon was placed at the sclera 2–3 mm from the limbus with episcleral bites (Fig 1F) so that the membrane was tightly adherent on the entire corneal surface. 10/0 Nylon or Vicryl interrupted sutures were also placed between the AM and the recessed conjunctiva after the excess membrane was trimmed. Topical neomycin/polymyxin B/dexamethasone suspension (Alcon, Ft Worth, TX, USA) was instilled and the eye patched. From the first postoperative day patients were treated with topical preservative free methyl prednisolone (BPEI pharmacy) or prednisolone acetate 1% (Allergan, Irvine, CA, USA) four times a day and ofloxacin 0.3% (Allergan, Irvine, CA, USA) three times daily. The latter was discontinued when complete

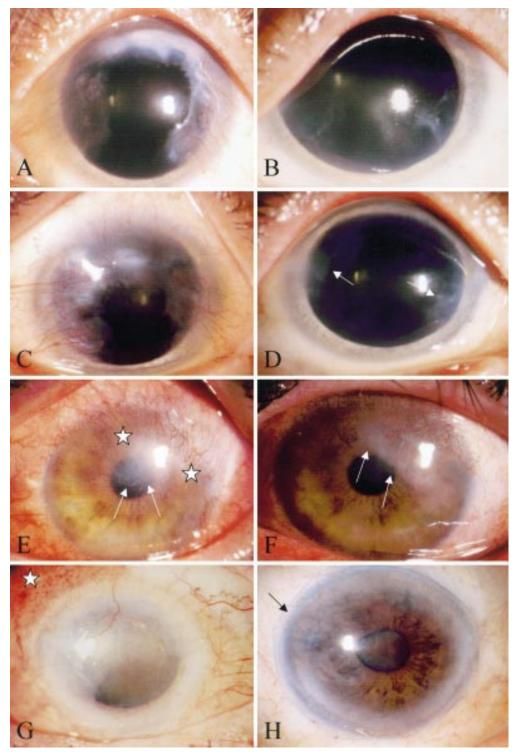

Figure 2 Comparison of preoperative (left panels) and postoperative (right panels) corneal appearance following AMT. Patient No 8 complained of severe photophobia and decreased vision. Bilateral contact lens induced LSCD involved 300° of the right limbus (A) and 270° of the left limbus (C). Following AMT, a clear, smooth, and avascular epithelial surface was noted in the right cornea 23.5 months (B) and in the left cornea 21 months postoperatively (D). Patient No 4 with 270° of LSCD due to a chemical burn (E) resulting in prominent vascularisation (delineated by white stars) and an irregular epithelium (white arrows) affecting the visual axis. 23 months after AMT, the cornea became less inflamed and vascularised with residual stromal haze (white arrows) (F). Patient No 12 with CIN (white star) involving 330° of the limbus (G). Following excision of the lesion, removal of fibrovascular pannus, and AMT, the cornea became avascular, smooth, and stable 6 months postoperatively (H). Black arrow indicates the limbal running 10/0 nylon suture.

epithelialisation was noted, while the former was tapered off over the course of 1-2 months. Patients were followed with particular attention to the clinical and photographic documentation of inflammation and revascularisation.

Results

A total of 17 eyes of 15 patients underwent AMT for partial LSCD and each was followed up for more than 1 year with a mean period of 25.8 (SD 2.5) months. Nine patients were male and six

female with a mean age of 42.3 (4.6) years (Table 1). The extent of the LSCD involved from 90° to nearly 360° of the limbus. In two cases (Nos 14 and 15) of nearly 360° of limbal involvement the central corneal epithelium appeared intact and clear. Surgery was uneventful in all cases; in particular there were no episodes of postoperative graft infection or rejection. All eyes showed less inflammation and vascularisation immediately postoperatively, and this effect was maintained or improved over the entire follow up period (for examples see Fig 2B, D, F, H) even in those whose stromal vascularisation recurred with time (patient Nos 2, 4, 7, and 10). In the 10 eyes in which it was recorded, the mean time to complete corneal and conjunctival epithelialisation was 22.8 (5.0) days. All eyes maintained a smooth and stable corneal epithelial surface at the last follow up visit without recurrent erosion or persistent epithelial defect. As a result, visual acuity was improved in the large majority of cases. Excluding those whose visual potential was limited by pre-existing or concomitant disease (case No 2 by radiation induced optic neuropathy, case No 9 by total retinal detachment, and case No 12 by established age related macular degeneration), visual acuity improved in 13 eyes (92.9%) and decreased in one eye (7.1%) of the remaining 14 eyes. Of these cases, five eyes (38.5%) gained at least six lines, two eyes (15.4%) gained four to five lines, and six eves (46.2%) gained one to three lines of Snellen acuity. The one eye of case No 3 lost three lines; this eye suffered from a bilateral alkali burn and

had previously undergone a rotational autopenetrating keratoplasty followed by a conjunctival flap. The cause was due to progression of central corneal fibrosis and thinning after AMT. Of the 14 cases with the complaint of pain or photophobia, these symptoms completely resolved in 12 cases (85.7%) and significantly reduced in two cases (14.3%). One patient (case No 9) underwent evisceration for phthisis bulbi 14 months following AMT. Owing to trauma induced dislocation, the AM had to be replaced in the child (case No 2). Postoperative complications were minimal and included the removal of loose sutures and in one case temporary treatment with systemic cyclosporin A for an idiopathic inflammatory reaction between the AM edge and the host conjunctiva. In particular no cases of inadvertent perforation or elevated intraocular pressure occurred.

REPRESENTATIVE CASES Case 13

A 28 year old woman sustained a chemical burn to her left eye resulting in photophobia, decreased vision and sustained hyperaemia, the right eye was unaffected. At presentation the best corrected visual acuity (BCVA) was 20/25 left eye with a mild ptosis. Slit lamp examination revealed loss of the palisades of Vogt and fibrovascular pannus invading the peripheral cornea for 300°; the central cornea was intact and clear (Fig 3A). The diagnosis of partial LSCD was made clinically and the patient underwent AMT. At surgery, a peritomy was performed in

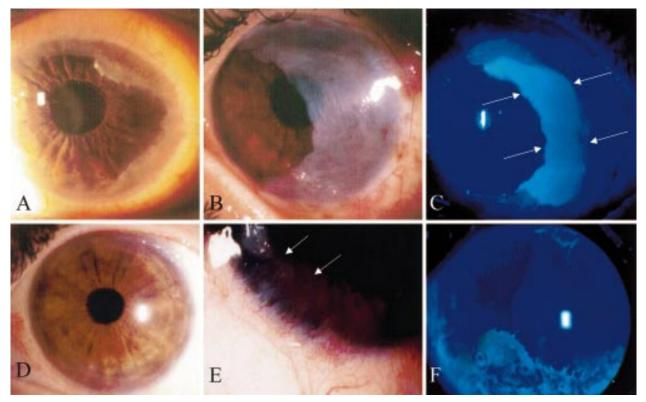

Figure 3 Comparison of preoperative and postoperative appearances of case No 13 with LSCD arising from a chemical burn. Prominent fibrovascular pannus of 300° noted at presentation extending from 11 to 9 o' clock (A). Nine days following AMT and superficial keratectomy (B), the eye was non-inflamed and AM was held in place by a running 10/0 nylon suture. The AM was partially epithelialised with a residual central defect apparent on fluorescein staining (arrows) (C). Four months postoperatively, the cornea was transparent with an intact and smooth epithelial surface (D). However, 8 months postoperatively progressive vascularisation and conjunctivalisation (arrows) arose from the limbal area that was originally to be mildly affected and not excised or covered with AM (E). Delayed fluorescein staining was noted in the area of corresponding epithelial irregularity (F).

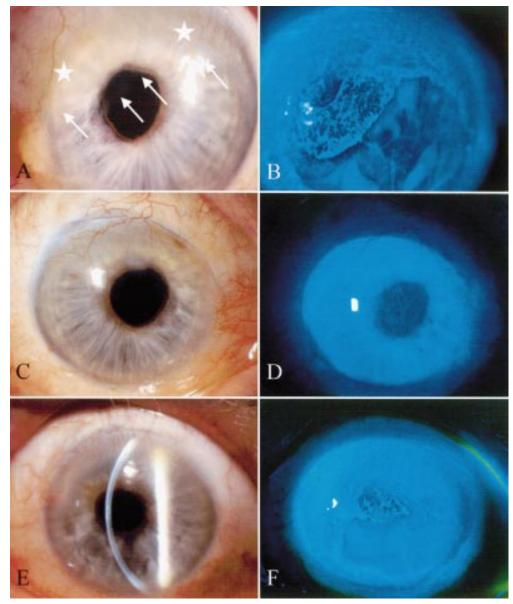

Figure 4 Preoperative and postoperative appearances of case 14 with idiopathic LSCD. At presentation, prominent fibrovascular pannus was noted (white stars) to involve nearly 360° of the limbus (A). This was associated with an irregular epithelium (white arrows) characterised by delayed fluorescein uptake (B). Two months following AMT the corneal surface showed no recurrence of the fibrovascular pannus (C) with a restored epithelial integrity demonstrated by fluorescein staining (D) although a prominent stromal vessel was still apparent at 12 o' clock. This appearance contrasted with the fellow eye (E), which acted as a control as no surgery was performed. In this eye the epithelial irregularity is still evidenced by delayed fluorescein uptake (F).

the area of the LSCD and subconjunctival fibrous tissue that appeared to be the worst, followed by a conjunctival recession of between 5-7 mm from the limbus. Using this plane, fibrovascular pannus was excised from the cornea by blunt dissection and an AMT graft placed over the defect only using interrupted 10/0 Vicryl sutures over the resected sclera and completed with a 10/0 nylon running suture over the limbal region. The area from 7 to 10 o' clock was left uncovered with no dissection at the limbus. Nine days postoperatively the membrane was noted to be securely in place (Fig 3B) and partially epithelialised (Fig 3C). Three months postoperatively the AM dissolved over the cornea (Fig 3D) resulting in a transparent and stable ocular surface with a BCVA of 20/60. Eight months postoperatively, however, the area

that was left unoperated—that is, not covered by AM, showed progressive vascularisation and conjunctivalisation (Fig 3E). This region was characterised by an irregular epithelial surface which displayed delayed fluorescein uptake caused by poor epithelial integrity (Fig 3F). At final follow up 21 months following surgery the operated area remained stable and non-inflamed and the patient was minimally symptomatic with a BCVA of 20/20.

Case 14

A 52 year old woman initially presented to the referring ophthalmologist with a 5 year history of photophobia, ocular irritation, and decreasing vision worse on the right eye. No previous history of atopy or significant systemic illness was obtained. Bilateral corneal peripheral

fibrovascular pannus was observed with conjunctival foreshortening worse on the right, and a BCVA of 20/60 right eye and 20/40 left eve. Immunofluorescence studies of a conjunctival biopsy were inconsistent with ocular cicatricial pemphigoid and no eosinophils were observed in the specimen. Cataract surgery of the right eye was followed by deterioration of the condition and no improvement was obtained with topical steroids or topical and systemic antibiotics. Corneal topography revealed increasing astigmatism and at the time of referral she complained of severe photophobia, foreign body sensation, ocular irritation, and progressive loss of vision. Examination revealed a BCVA of 20/100 right eye and 20/60 left eye with fine pannus predominantly of the superior and inferior limbus affecting the right eye (Fig 4A) more than the left and associated with poor epithelial integrity (Fig 4B). Lipid tear deficiency was diagnosed on the basis of meibomium orifice metaplasia, short tear break up time (3 seconds), and facial rosacea. Floppy eyelid syndrome was also present but corneal, conjunctival, and lid margin sensitivity measured with the Bonnet-Cochet aesthesiometer was normal. The diagnosis of idiopathic, bilateral LSCD affecting almost 360° of the right limbal zone was made on the basis of the clinical examination and impression cytology findings. Excision of the fibrovascular pannus to the intact corneal epithelium followed by AMT of the right eye (Fig 1). Despite topical treatment with preservative-free methylprednisolone (BPEI pharmacy), the procedure was followed by marked inflammation of the host conjunctiva and systemic immunosuppression with cyclosporin A was commenced. The membrane was re-epithelialised 30 days postoperatively and the cyclosporin A discontinued 2 months later. Two months following the procedure the patient reported that the right eye was comfortable and non-photophobic, examination revealed the eye to be non-inflamed with a clear, smooth, intact corneal epithelial surface (Fig 4C and D). The BCVA was improved at 20/30 right eye and unchanged on the left at 20/60 at final follow up 13 months following surgery. This contrasted with the left eye which had been maintained on medical treatment only and displayed no change in the corneal findings of vascularisation (Fig 4E) and poor epithelial integrity (Fig 4F).

Discussion

In this report, we have shown that AMT ameliorated annoying photophobia or pain, facilitated rapid epithelialisation, restored a normal corneal epithelial surface, and improved the final visual acuity in the majority of these 17 consecutive eyes with partial LSCD. Photophobia and ocular discomfort were abolished in 85.7% and substantially reduced in the remaining 14.3% of the 14 patients who presented with these complaints. Epithelialisation of the entire membrane covered surface took an average of 22.8 days. Excluding the three eyes with limited visual potential due to radiation optic neuropathy, macular degeneration, or total retinal detachment, 92.9% of eyes gained visual acuity with 42.9% of eyes gaining one to three lines, 14.3% gaining four to five lines, and 35.7% gaining six or more lines. These findings substantiate our earlier report,32 and more importantly confirmed that this favourable outcome could be maintained in all of the above cases for more than 1 year of follow up (with a mean of 25.8 months). Collectively, these data support the hypothesis that AMT can help preserve and expand the remaining limbal epithelial stem cell population in vivo that is left in partial LSCD. This effect was noted even in eyes with more than 300° of LSCD. In two cases of nearly total LSCD (cases 14 and 15), we found AMT was still workable if a central island of epithelium remained intact. This observation suggested that surviving islands of transient amplifying cells were worth preserving and may have contributed to the regeneration of the corneal epithelium. In these two cases, the defect healed in 15 and 30 days, respectively, despite the nearly total loss of limbus. Taken together these observations have prompted us to propose the use of AMT as a first line procedure to treat patients suffering from partial LSCD. Because no transplantation of autologous or allogeneic limbal epithelial stem cells is needed, the potential complications of systemic immunosuppression and risk to the donor eye can be avoided. In one of our reported cases (case 14) we did employ systemic immunosuppression for a 2 month period. In this case the idiopathic inflammation at the junction between the conjunctiva and AM was noted to resolve fairly rapidly without the features of hypopyon uveitis recently reported following repeated AMT for deep trophic ulcer.37

The beneficial effect of AMT may be due in part to the restoration of an intact basement membrane that is invariably damaged in LSCD. Basement membrane is known to support epithelial cell adhesion, differentiation, and migration (see review by Tseng and Tsubota³⁸), and to suppress epithelial cell apoptosis.³⁹ Compositionally, the basement membrane component of the amniotic membrane resembles that of the conjunctiva.⁴⁰ Amniotic membrane basement membrane is an ideal substrate for supporting the growth of epithelial progenitor cells by prolonging their life span and maintaining their clonogenicity.41 This action explains why AMT facilitates epithelialisation for persistent corneal epithelial defects with stromal ulceration.35 42-45 In tissue culture, amniotic membrane supports epithelial cells grown from explant cultures^{44 46 47} and other cultures,⁴⁸ and maintains their normal morphology and differentiation. The resultant graft with an epithelial cell layer and amniotic membrane can be successfully transplanted back to reconstruct the damaged corneal surface in rabbits^{47 48} and in humans.48 49

The stromal side of the membrane may also provide additional benefit in treating LSCD. We have reported that this side contains a unique matrix component that suppresses TGF- β signalling, and the proliferation and myofibroblast differentiation of normal human corneal and limbal fibroblasts⁵⁰ and normal conjunctival and pterygium body fibroblasts.⁵¹

This action explains why AMT reduces fibrosis during conjunctival surface reconstruction,^{36 52} prevents recurrent scarring after pterygium removal,⁵³⁻⁵⁵ and reduces corneal haze following phototherapeutic keratectomy and photorefractive keratectomy.55-58 The stromal matrix of the membrane can also exclude inflammatory cells,58 59 and contains growth factors60 and several forms of protease inhibitors.61 These actions explain why stromal inflammation is reduced after AMT^{35 36} and corneal neovascularisation is mitigated.62 Collectively, these actions are useful to prepare a stromal bed that may subsequently support limbal epithelial stem cells (for review see Tseng³). In this manner, AMT has been used either simultaneously or following the transplantation of allogeneic limbal epithelial stem cells to treat patients with total LSCD.^{31 32 54 63-66} Taken together, these findings and the results of the present study suggest that AMT may be superior to repeated debridement of the conjunctivalised corneal surface which has been reported to be effective in six cases of partial LSCD with a follow up less than 8 months^{67 68} although a randomised clinical trial would be required to answer this question.

In summary, this report demonstrates that AMT is a safe and effective procedure to restore the corneal epithelial surface in patients with partial LSCD. By avoiding the potential complications of autograft or allograft transplantation of limbal tissue, AMT may offer a superior alternative. Future studies directed to the molecular mechanism by which AM may help preserve and expand limbal epithelial stem cells may clarify our understanding of this unique biological matrix and unravel other potential clinical applications.

Supported in part by an unrestricted grant from Research to Prevent Blindness, Inc, New York, USA and in part by a research fellowship grant (to DFA) from the TFC Frost Charitable Trust, UK

Proprietary interest: SCGT has filed a patent on preparation and clinical uses of amniotic membrane

- 1 Schermer A, Galvin S, Sun T-T. Differentiation-related expression of a major 64K corneal keratin in vivo and in
- culture suggests limbal location of corneal epithelial stem cells. *J Cell Biol* 1986;103:49–62.
 2 Cotsarelis G, Cheng SZ, Dong G, et al. Existence of slow-cycling limbal epithelial basal cells that can be preferentially simulated to proliferate: implications on epithelial stem cells. *Cell* 1989;57:201–9.
- 3 Tseng SCG. Regulation and clinical implications of corneal epithelial stem cells. Mol Biol Rep 1996;23:47–58.
 4 Tseng SCG, Sun T-T. Stem cells: ocular surface maintenance. In: Brightbill FS, ed. Corneal surgery: theory, technique, and tissue. St Louis: Mosby, 1999:9–18.
- 5 Puangsricharern V, Tseng SCG. Cytologic evidence of corneal diseases with limbal stem cell deficiency. Ophthalmology 1995;102:1476-85. 6 Tsai RJF, Sun T-T, Tseng SCG. Comparison of limbal and
- conjunctival autograft transplantation for corneal surface reconstruction in rabbits. *Ophthalmology* 1990;97:446–55.
 Kenyon KR, Tseng SCG. Limbal autograft transplantation
- for ocular surface disorders. Ophthalmology 1989;96:709-
- Copeland RA, Char DH. Limbal autograft reconstruction after conjunctival squamous cell carcinoma. Am J Ophthal-mol 1990;110:412–15.
- 9 Kenyon KR. Limbal autograft transplantation for chemical and thermal burns. *Dev Ophthalmol* 1989;**18**:53–8. 10 Jenkins C, Tuft S, Liu C, *et al.* Limbal transplantation in the
- management of chronic contact-lens-associated epithelio-pathy. Eye 1993;7:629-33.
- 11 Ronk JF, Ruiz-Esmenjaud S, Osorio M, et al. Limbal conjunctival autograft in a subacute alkaline corneal burn. Cornea 1994;13:465–8. 12 Tan DTH, Ficker LA, Buckley RJ. Limbal transplantation.
- Ophthalmology 1996;103:29-36.

- 13 Holland EJ. Epithelial transplantation for the management of severe ocular surface disease. Trans Am Ophthalmol Soc
- 1996;**94**:677–743. 14 Mashima Y, Yamada M, Yamada H, *et al.* Limbal autograft transplantations for chronic ocular surface failure. Jpn J Clin Ophthalmol 1993;47:607-10.
- 15 Morgan S, Murray A. Limbal autotransplantation in the acute and chronic phases of severe chemical injuries. Eye 1996:10:349-54.
- 16 Frucht-Pery J, Siganos CS, Solomon A, et al. Limbal cell autograft transplantation for severe ocular surface disor-ders. Graefes Arch Clin Exp Ophthalmol 1998;236:582-7.
- Cardoen L, Foets B. Limbal transplantation after chemical injuries of the eye. Bull Soc Belge Ophtalmol 1999;272:105-17 10.
- Gerard M, Merle H, Chiambaretta F, et al. Surgical techniques of limbal autotransplantation in severe and recent eye burns. J Fr Ophtalmol 1999;22:502-6.
 Moldovan SM, Borderie V, Baudrimont M, et al. Treatment of unliateral limbal stem cell deficiency syndrome by limbal autograft. J Fr Ophtalmol 1999;22:302-9.
 Rao SK, Rajagopal R, Sitalakshmi G, et al. Limbal autografting comparison of result in the acute and
- autografting: comparison of results in the acute and chronic phases ocular surface burns. Cornea 1999;18:164and 71.
- 21 Gatinel D, Nghiem MH, Chaine G. Early limbal autograft after alkali burn of the ocular surface. J Fr Ophtalmol 1999; 22:76-8.
- 22 Chen JJY, Tseng SCG. Corneal epithelial wound healing in partial limbal deficiency. *Invest Ophthalmol Vis Sci* 1990;31: 1301–14.
- 23 Chen JJY, Tseng SCG. Abnormal corneal epithelial wound healing in partial thickness removal of limbal equivolution in partial thickness removal of limbal equivolution. *Invest Ophthalmol Vis Sci* 1991;32:2219–33.
 Holland EJ, Schwarz GS. The evolution of epithelial transplantation for severe ocular surface disease and a proposed
- classification system. Cornea 1996;15:549–56. 25 Basti S, Mathur U. Unusual intermediate-term outcome in
- three cases of limbal autograft transplantation. Ophthalmology 1999;106:958-63.
- 26 Kenyon KR, Rapoza PA. Limbal allograft transplantation for ocular surface disorders. Ophthalmology 1995; 102(Suppl):101-2.
- Tsai RJF, Tseng SCG. Human allograft limbal transplanta-tion for corneal surface reconstruction. *Cornea* 1994;13: 389–400. 27
- Tsubota K, Toda I, Saito H, et al. Reconstruction of the cor-neal epithelium by limbal allograft transplantation for 28 severe ocular surface disorders. Ophthalmology 1995;102: 1486-96
- 29 Theng JTS, Tan DTH. Combined penetrating keratoplasty and limbal allograft transplantation for severe corneal
- and initial anograti transplantation for severe corrient burns. Ophthalmic Surg Lasers 1997;28:765–8.
 30 Dua HS, Azuara-Blanco A. Allo-limbal transplantation in patients with limbal stem cell deficiency [see comments]. Br f Ophthalmol 1999;83:414–19.
- Tsubota K, Satake Y, Kaido M, et al. Treatment of sever ocular surface disorders with corneal epithelial stem-cell
- transplantation. N Eng J Med 1999;340:1697–703.
 32 Tseng SCG, Prabhasawat P, Barton K, et al. Amniotic membrane transplantation with or without limbal allografts. for corneal surface reconstruction in patients with limbal stem cell deficiency. Arch Ophthalmol 1998;116:431-41.
- Kinoshita S. New approaches to human ocular surface epi-thelium. From basic understanding to clinical application. In: Kinoshita S, Ohashi Y, eds. *Ist Annual Meeting of the* 33 Kyoto Cornea Club. Amsterdam/New York: Kugler Publica-tions, 1995:33–41.
- Prabhasawat P, Tseng SCG. Impression cytology study of epithelial phenotype of ocular surface reconstructed by preserved human amniotic membrane. Arch Ophthalmol 1997:115:1360-7
- Lee S-H, Tseng SCG. Amniotic membrane transplantation for persistent epithelial defects with ulceration. Am \mathcal{J} Ophthalmol 1997;123:303-12
- Tseng SCG, Prabhasawat P, Lee S-H. Amniotic membrane 36 *f* Ophthalmol 1997;**124**:765–74.
- Gabler B, Lohmann CP. Hypopyon after repeated trans plantation of human amniotic membrane onto the corneal surface. Ophthalmology 2000;107:1344-6.
- 38 Tseng SCG, Tsubota K. Important concepts for treating ocular surface and tear disorders. Am J Ophthalmol 1997;124:825–35.
- Boudreau N, Sympson CJ, Werb Z, et al. Suppression of ICE and apoptosis in mammary epithelial cells by extracellular matrix. *Science* 1995;**267**:891–3.
- 40 Fukuda K, Chikama T, Nakamura M, et al. Differential dis-tribution of subchains of the basement membrane components type IV collagen and laminin among the amniotic membrane, cornea, and conjunctiva. Cornea 1999;18:73–9
- 41 Meller D, Pires RTF, Tseng SCG. Ex vivo preservation and expansion of human limbal epithelial progenitor cells by amniotic membrane. Invest Ophthalmol Vis Sci 1999;40:
- 42 Taylor RJ, Wang MX. Rate of re-epithelialization following amniotic membrane transplantation. Invest Ophthalmol Vis Sci 1998:39:S1038.
- Kruse FE, Rohrschneider K, Völcker HE. Multilayer amniotic membrane transplantation for reconstruction of deep corneal ulcers. *Ophthalmology* 1999;**106**:1504–11.
- 44 Meller D, Tseng SC. Conjunctival epithelial cell differentiation on amniotic membrane. Invest Ophthalmol Vis Sci 1999:40:878-86.

- 45 Azuara-Blanco A, Pillai CT, Dua HS. Amniotic membrane transplantation for ocular surface reconstruction [see com-
- ments]. Br J Ophthalmol 1999;83:399–402. 46 Cho B-J, Djalilian AR, Obritsch WF, et al. Conjunctival epithelial cells cultured on human amniotic membrane fail to transdifferentiate into corneal epithelial-type cells. Cornea 1999;18:216-24.
- 47 Koizumi N, Inatomi T, Quantock AJ, et al. Amniotic membrane as a substrate for cultivating limbal corneal epithelial cells for autologous transplantation in rabbits. *Cornea* 1999:19:65-71.
- 48 Schwab IR. Cultured corneal epithelia for ocular surface disease. *Trans Am Ophthalmol Soc* 1999;**97**:891–6. 49 Tsai RJF. Corneal surface reconstruction by amniotic mem-

- 49 Tsai RJF. Corneal surface reconstruction by amniotic membrane with cultivated autologous limbo-corneal epithelium. *Invest Ophthalmol Vis Sci* 1998;39:S429.
 50 Tseng SCG, Li D-Q, Ma X. Suppression of TGF-β1, β2, β3, and TGF-β receptor II expression and myofbroblast differentiation in human corneal and limbal fibroblasts by amniotic membrane matrix. *J Cell Physiol* 1999;179:325–35.
 51 Foster CS, Shore JW, Rubin PA, et al. Long-term results of mucous membrane grafting in ocular cicatricial pemphigoid. Implications for patient selection and surgical considerations. *Ophthalmology* 1993;100:1283–8.
 52 Franch A, Rame P, Lambiase A, et al. Human amniotic membrane transplantation. *Invest Ophthalmol Vis Sci* 1998; 39:S90.
 53 Prabhasawat P, Barton K, Burkett G, et al. Comparison of
- 53 Prabhasawat P, Barton K, Burkett G, et al. Comparison of conjunctival autografts, amniotic membrane grafts and primary closure for pterygium excision. Ophthalmology 1997; 104:974–85.
- 54 Shimazaki J, Shinozaki N, Tsubota K. Transplantation of amniotic membrane and limbal autograft for patients with recurrent pterygium associated with symblepharon. Br J Ophthalmol 1998;82:235-40.
- 55 Kim JC, Lee D, Shyn KH. Clinical uses of human amniotic membrane for ocular surface diseases. In: Lass JH, ed. Advances in corneal research. New York: Plenum Press, 1997:117–34.
- 56 Choi YS, Kim JY, Wee WR, et al. Effect of the application of human amniotic membrane on rabbit corneal wound healing after excimer laser photorefractive keratectomy. Cornea 1998;17:389-95.

- 57 Kim JS, Park SW, Kim JH, *et al.* Temporary amniotic mem-brane graft promotes healing and inhibits protease activity in corneal wound induced by alkali burns in rabbits. Invest Ophthalmol Vis Sci 1998;39:590. Wang MX, Gray T, Prabhasawat P, et al. Corneal haze is
- 58 reduced by amniotic membrane matrix in excimer laser photoablation in rabbits. Invest Ophthalmol Vis Sci 1997;38: 405S.
- Park WC, Tseng SCG. Temperature cooling reduces keratocyte death in excimer laser ablated corneal and skin wounds. Invest Ophthalmol Vis Sci 1998;39:S449.
- Koizumi N, Inatomi T, Sotozono C, et al. Growth factor 60 mRNA and protein in preserved human amniotic membrane. Curr Eye Res 2001; (in press)
- Na BK, Hwang JH, Kim JC, et al. Analysis of human amni-61 otic membrane components as proteinase inhibitors for development of therapeutic agent of recalcitrant keratitis. Trophoblast Res 1999;13:459-66.
- 62 Kim JC, Tseng SCG. The effects on inhibition of corneal neovascularization after human amniotic membrane trans-plantation in severely damaged rabbit corneas. *Korean J Ophthalmol* 1995;9:32–46.
- Tsubota K, Satake Y, Ohyama M, et al. Surgical reconstruc-63 tion of the ocular surface in advanced ocular cicatricial pemphigoid and Stevens-Johnson syndrome. Am J Ophthalmol 1996;122:38-52.
- 64 Shimazaki J, Yang H-Y, Tsubota K. Amniotic membrane transplantation for ocular surface reconstruction in patients with chemical and thermal burns. Ophthalmology 1997;104:2068-76.
- 65 Tsubota K, Shimazaki J. Surgical treatment of children blinded by Stevens-Johnson syndrome. Am J Ophthalmol 1999:128:573-81
- 66 Dua HS, Azuara-Blanco A. Autologous limbal transplantation in patients with unilateral corneal stem cell deficiency. Br 7 Ophthalmol 2000;84:273-8.
- 67 Dua HS, Gomes JAP, Singh A. Corneal epithelial wound healing. Br J Ophthalmol 1994;78:401-8.
- 68 Dua HS. The conjunctiva in corneal epithelial wound heal-ing. Br J Ophthalmol 1998;82:141.